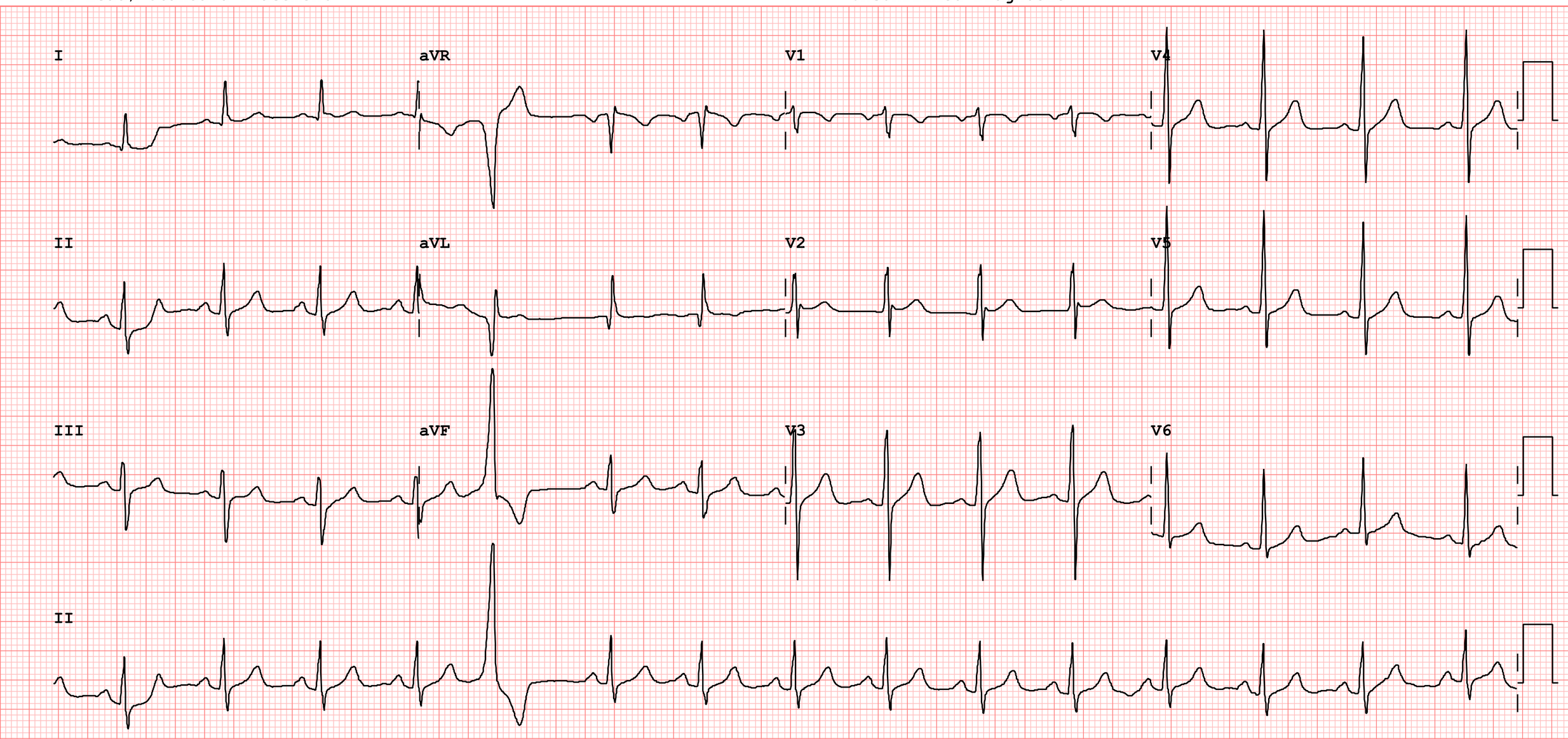
POTHARAJU SARANGAM 28/12/2020 11:21:03

65 Years Male SRINIVASA HEART CENTRE,HNK,WGL.

| | | | |
|---|---|---|---|
| Rate | 92 | . SINUS RHYTHM | normal P axis, V-rate 50- 99 |
| RR | 652 | . VENTRICULAR PREMATURE COMPLEX | V complex w/ short R-R interval |
| PR | 151 | . PROBABLE LEFT ATRIAL ENLARGEMENT | P >50mS, <-0.10mV V1 |
| QRSD | 83 | . RSR' IN V1 OR V2, RIGHT VCD OR RVH | QRS area positive & R' V1/V2 |
| QT | 345 | . BASELINE WANDER IN LEAD(S) V5,V6 | |
| QTcB | 427 | | |
| QTcF | 398 | | |
| --AXIS-- | | | |
| P | 70 | | |
| QRS | 17 | | |
| T | 71 | | |

- BORDERLINE ECG -

12 Lead; Standard Placement Unconfirmed Diagnosis




Device: Speed: 25 mm/sec Limb: 10 mm/mV Chest: 10.0 mm/mV F 60~ 0.15-150 Hz 100B CL P?